PROVA PRATICA 1

6 DOMANDE

INQUADRAMENTO DIAGNOSTICO

Domanda 1



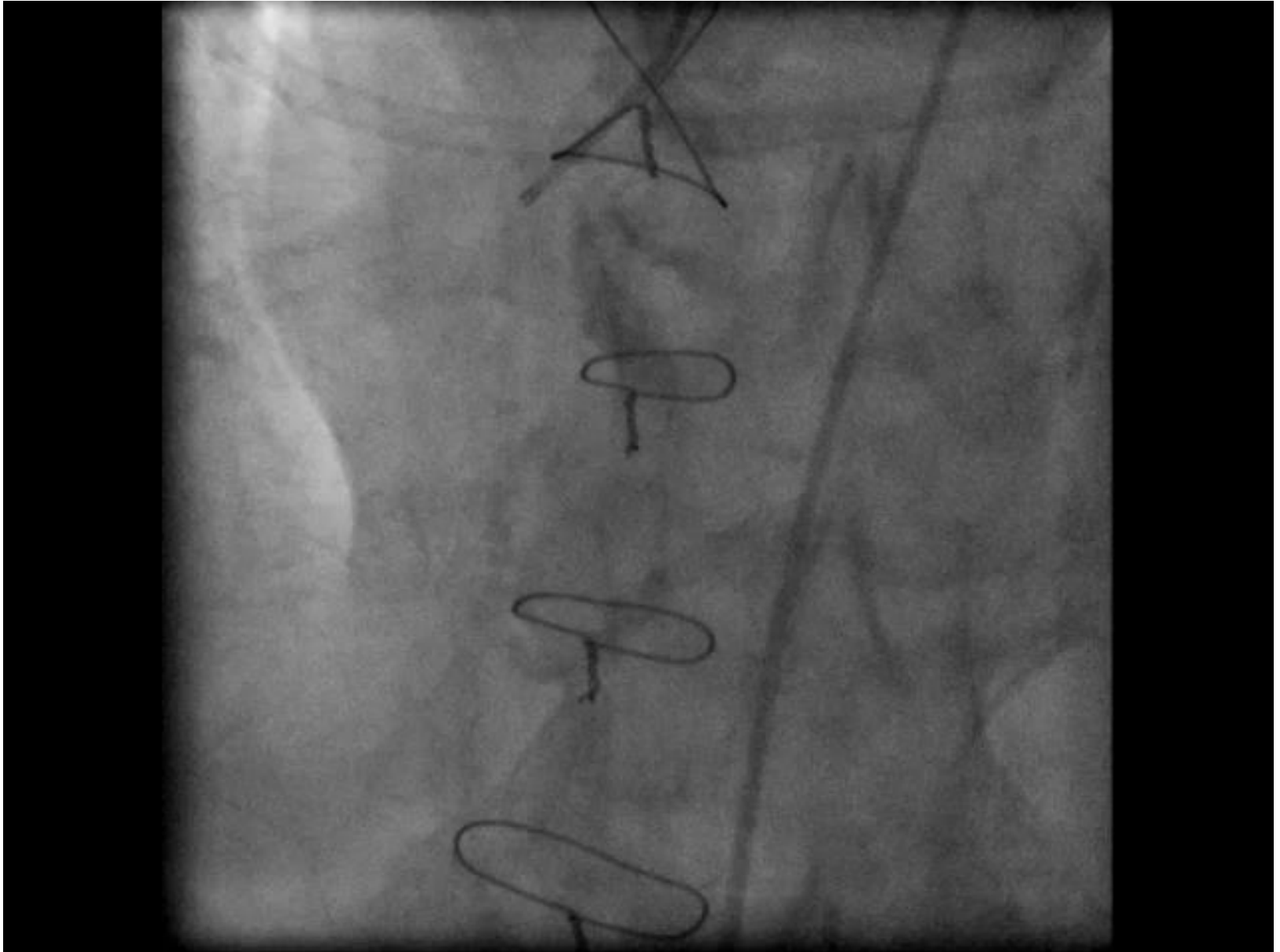

Domanda 2

Image size: 320 x 260
View size: 1622 x 1318
WL: 314 WW: 683

AI

1385736 (59 y , 59 y)
Cuore Standard
cine_4-chamber_retro
10



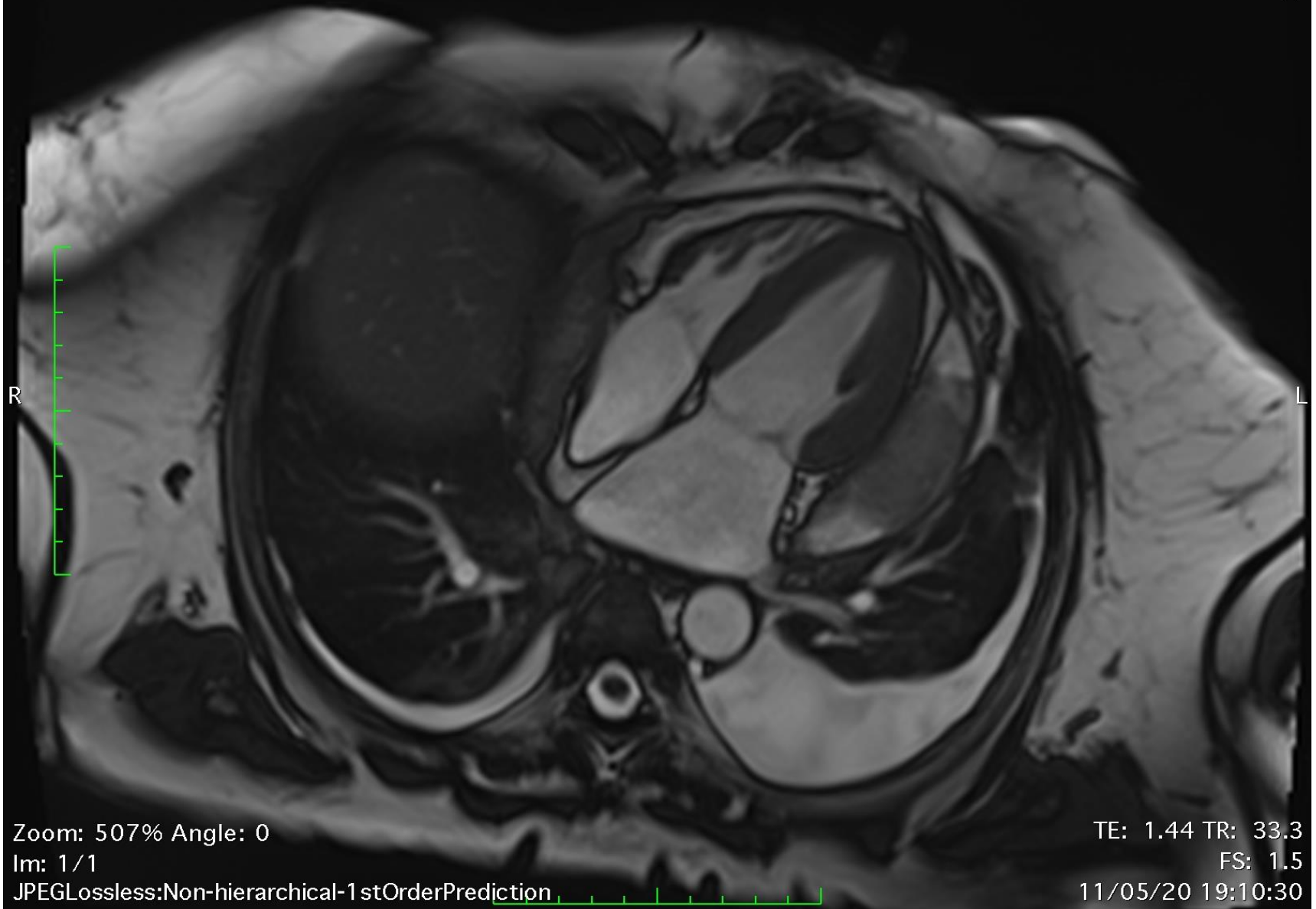

Domanda 3



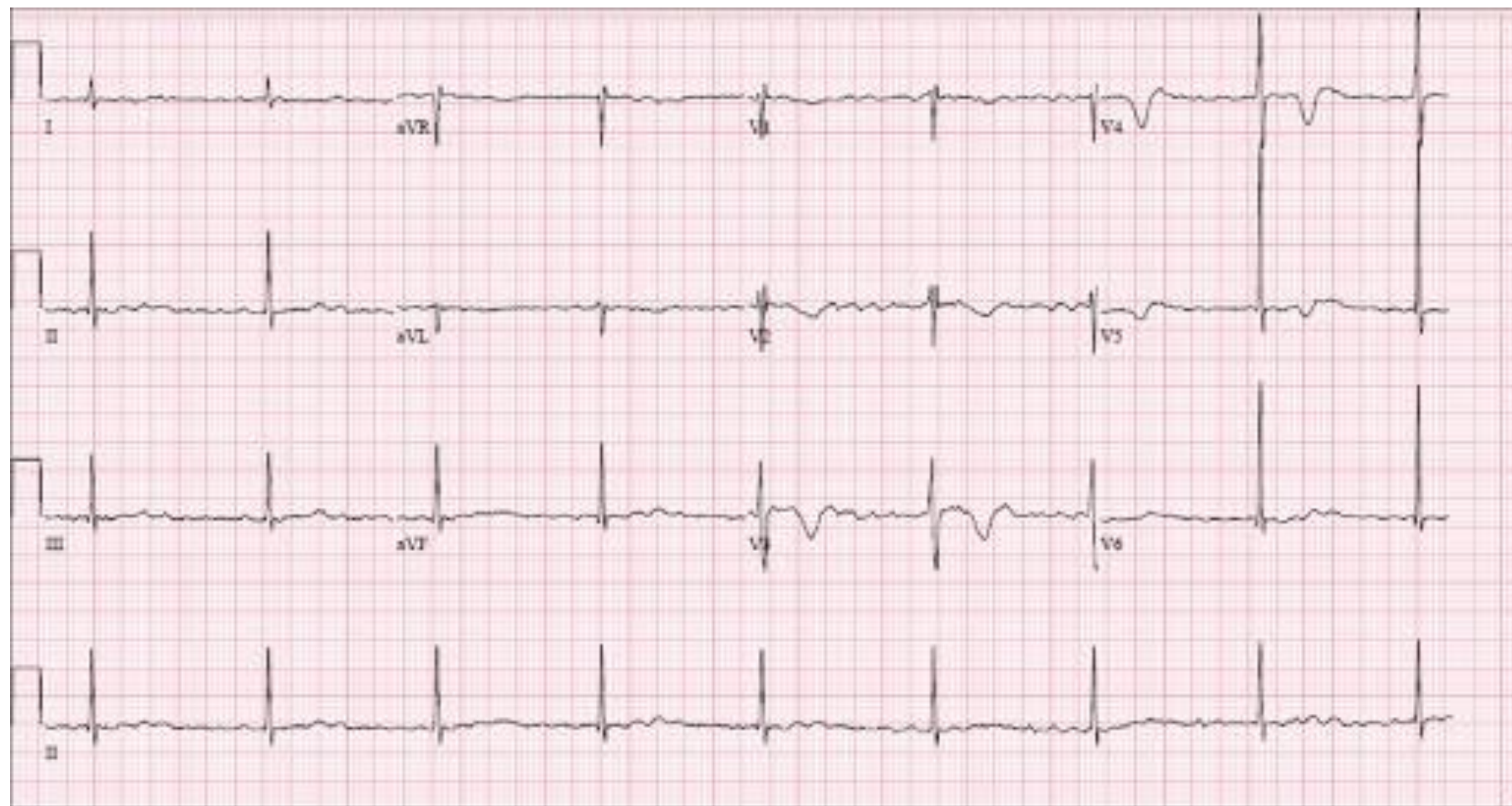

Domanda 4



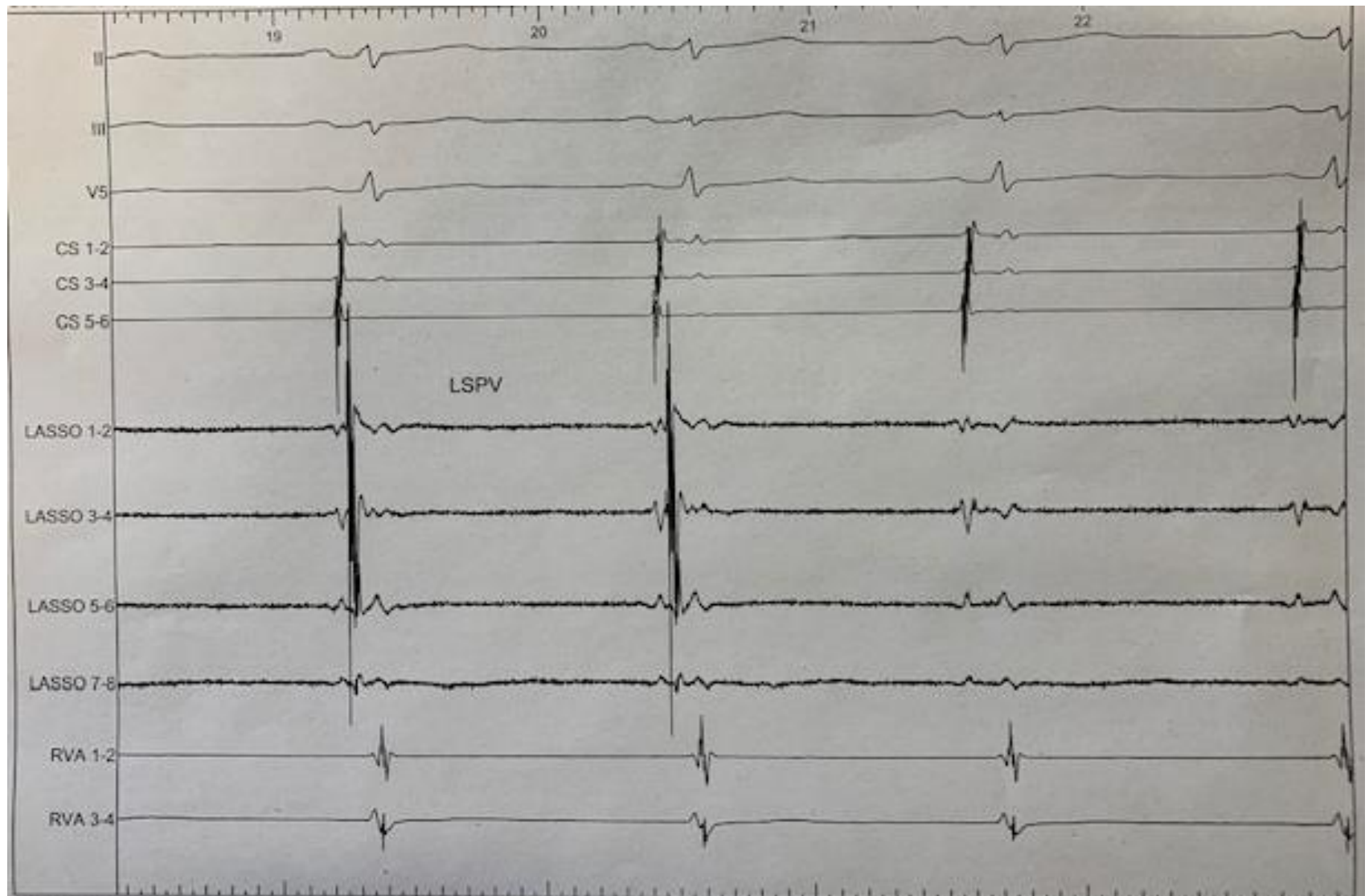

Domanda 5

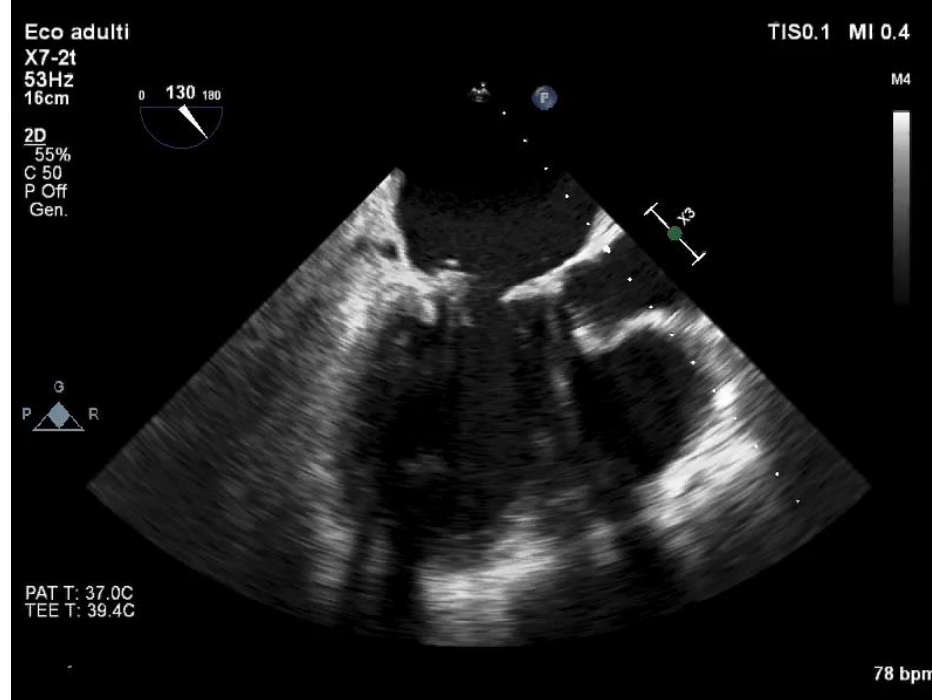

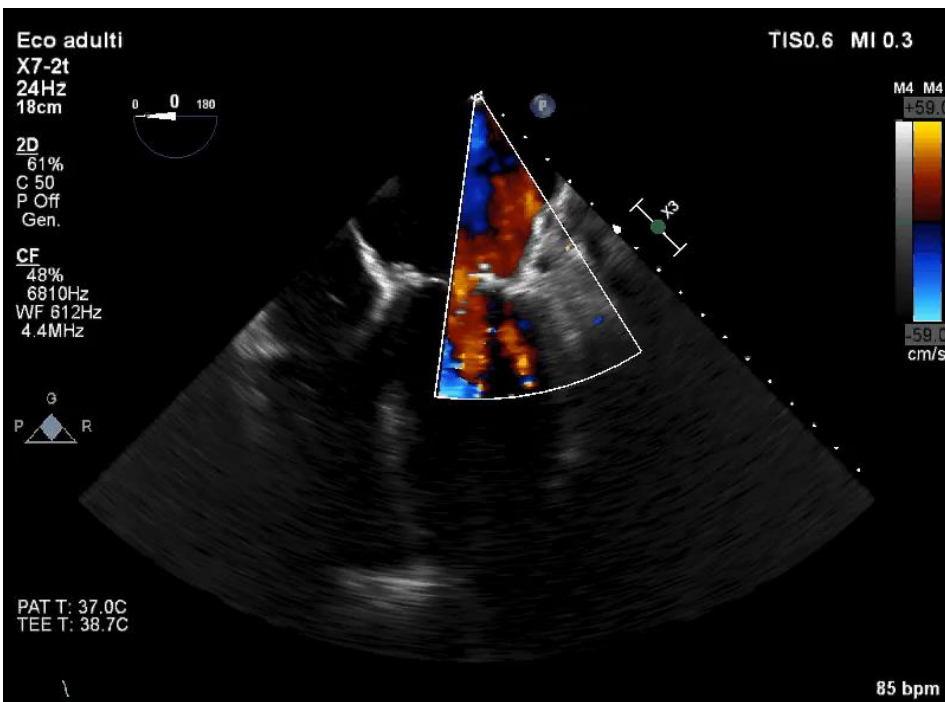

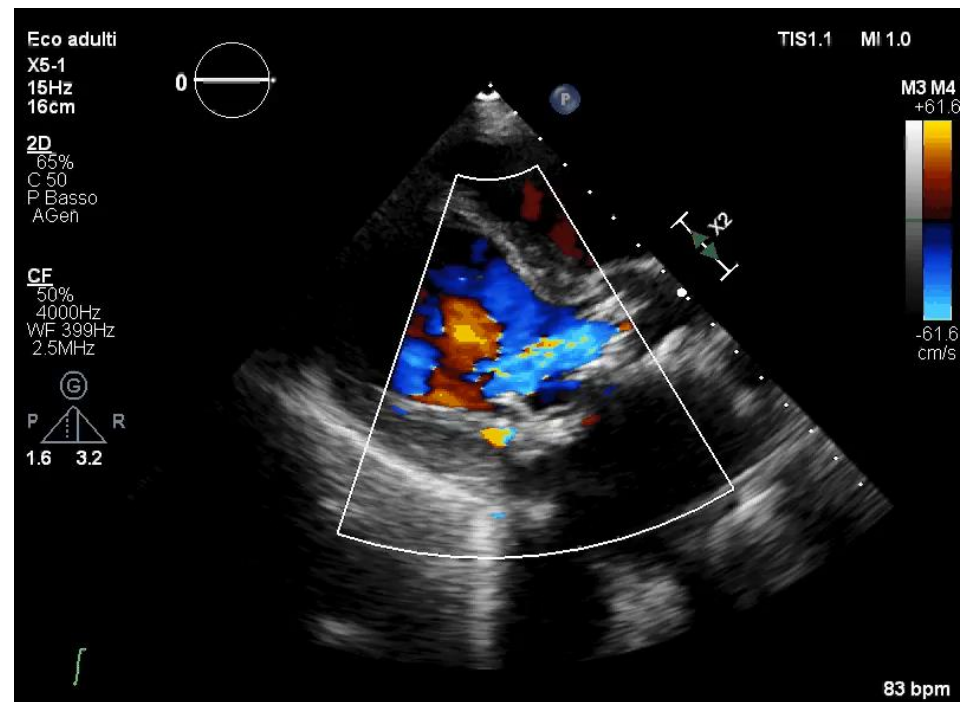

Domanda 6

A4C

A2C

A3C

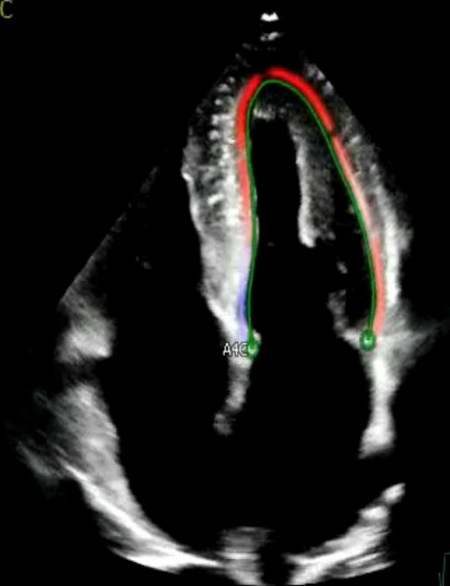

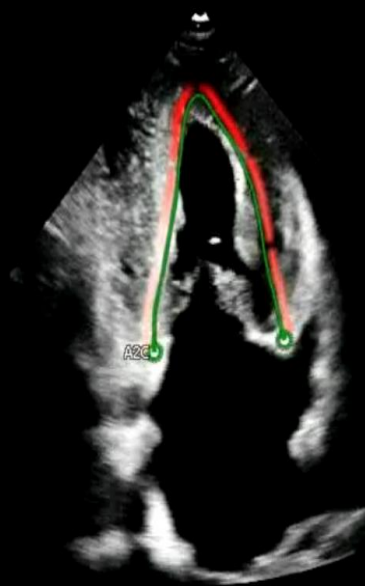

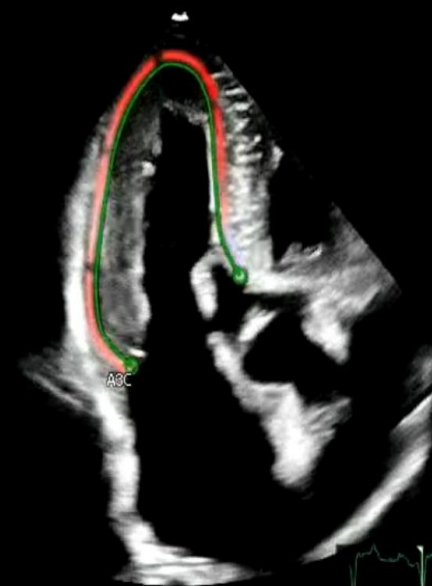

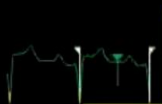

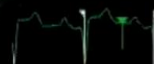

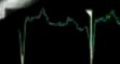

Globale

Lunghezza LV

Sistolica di picco
Deformazione longitudinale [%]

Tempo picco
Deformazione longitudinale [ms]



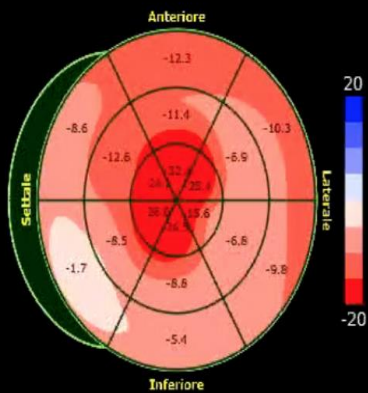

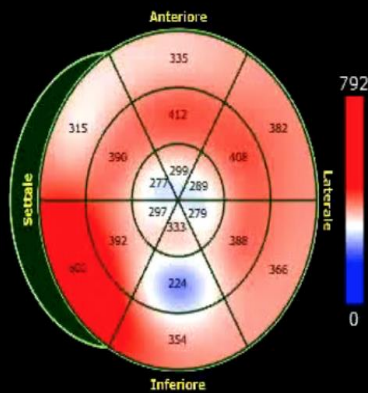

A4C Endo GLS picco: -13.3 %

A2C Endo GLS picco: -16.1 %

A3C Endo GLS picco: -12.8 %

Media Endo GLS picco: -14.0 %

100 %